

FIG.1

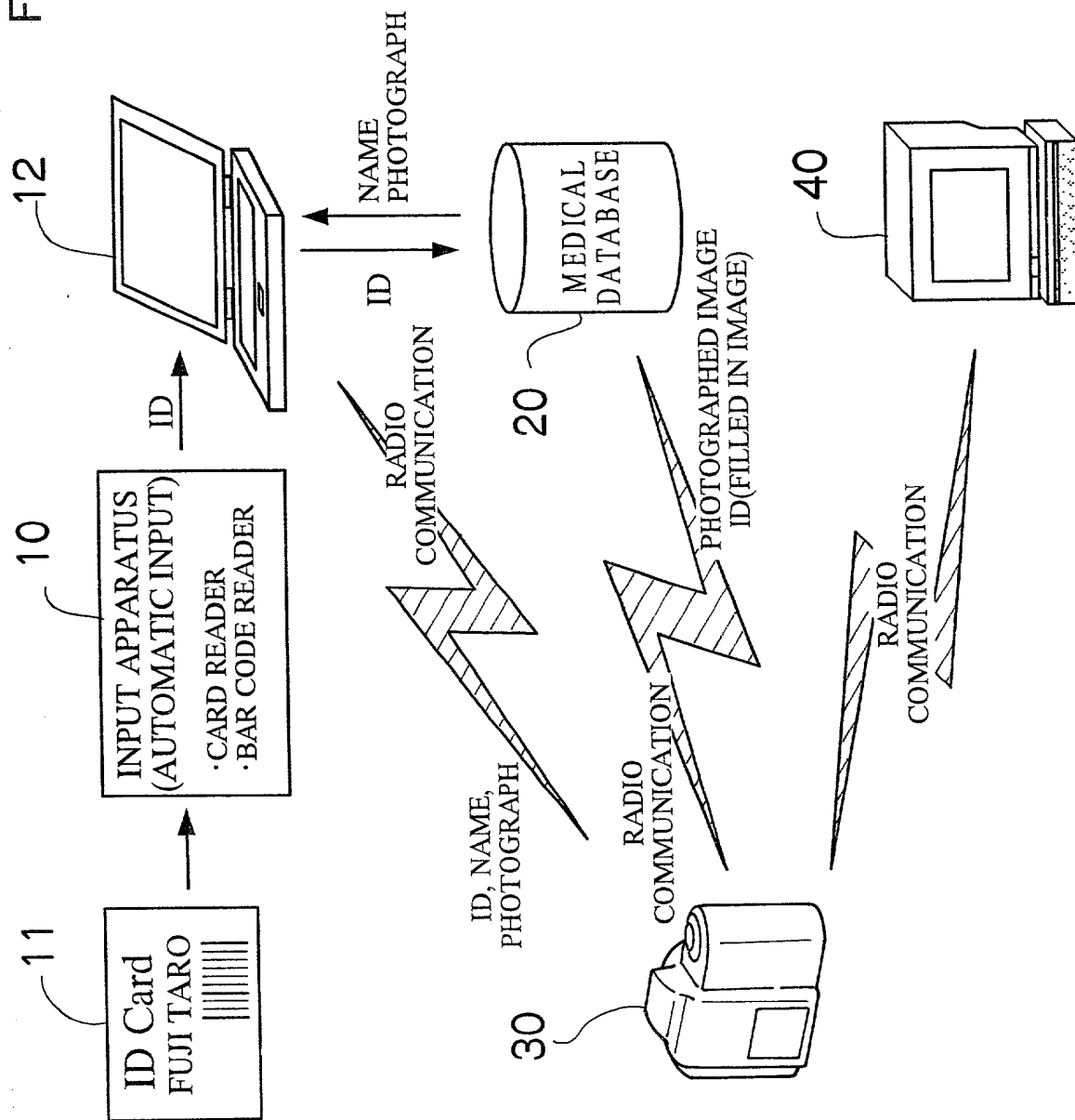

FIG.2

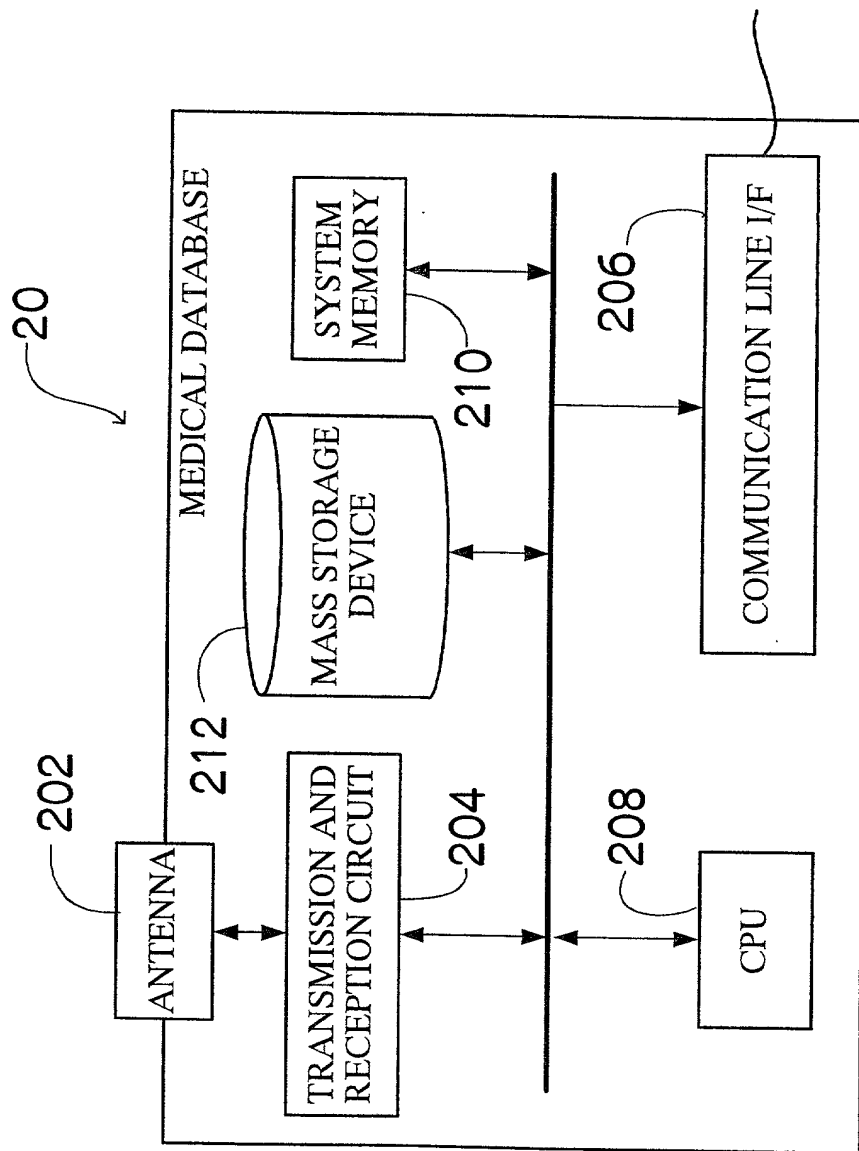

Figure 3 shows the relationship between the ID, Name, Disease Name, Hospitalized Date, Image Position, Photograph of Face, and Photograph of Affected Part.

FIG.3

| ID | NAME | DISEASE NAME | HOSPITALIZED DATE | IMAGE POSITION | PHOTOGRAPH OF FACE | PHOTOGRAPH OF AFFECTED PART |
|-------|-----------|--------------|-------------------|----------------|--------------------|--|
| 12345 | FUJI TARO | APPENDICITIS | 2000.12.19 | D:¥12345 | DSCF0001.JPG | DSCF0002.JPG DSCF0003.JPG DSCF0004.JPG |
| 67890 | FUJI YOKO | LEUKEMIA | 2000.12.20 | D:¥67890 | DSCF0001.JPG | DSCF0002.JPG DSCF0003.JPG DSCF0004.JPG DSCF0005.JPG |
| ... | ... | ... | ... | ... | ... | ... |

FIG.4

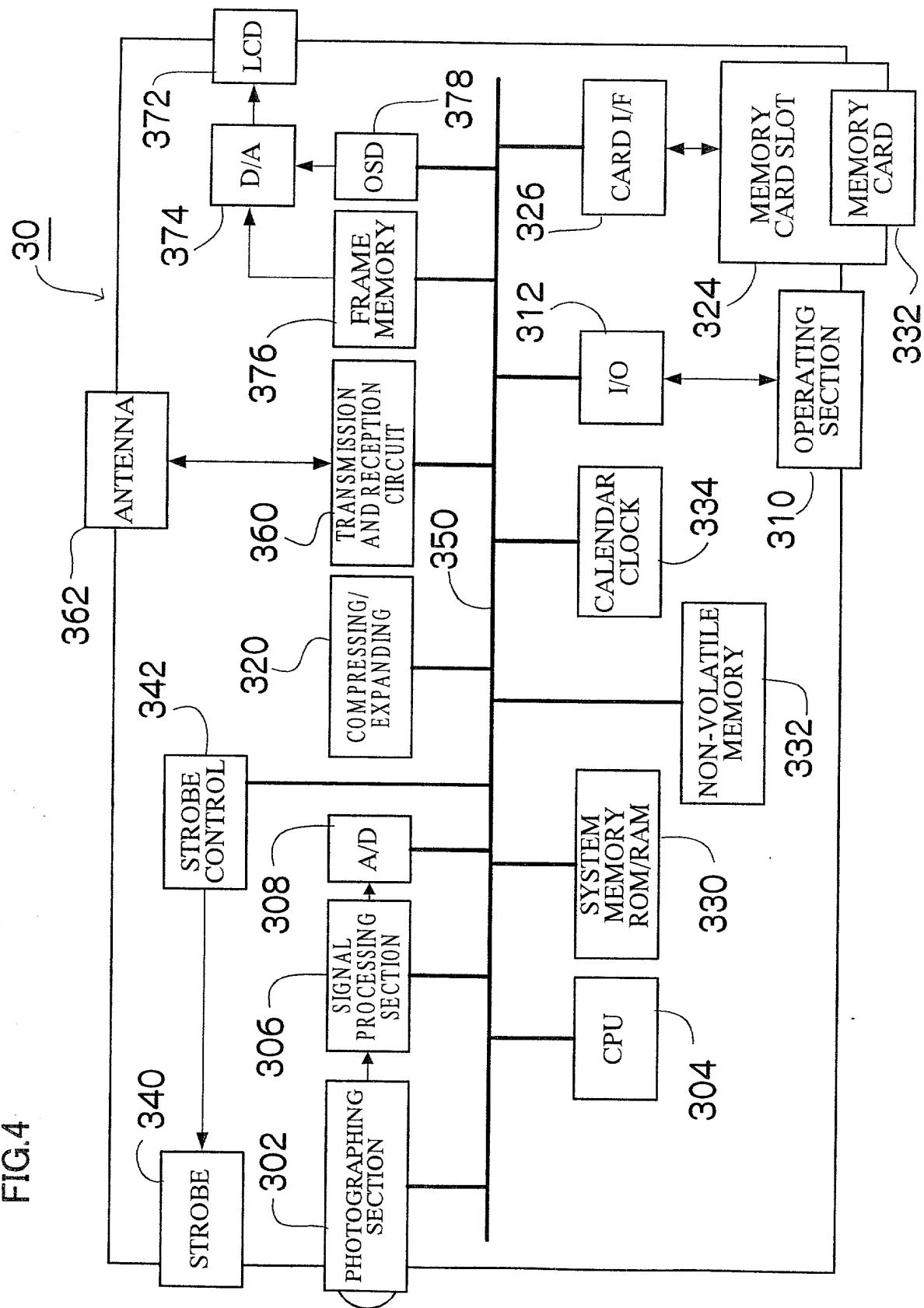

FIG.5

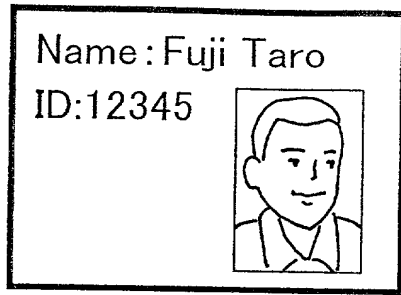

FIG.6

| | |
|------------|-----------------------|
| SOI | Start of Image |
| APP1 | Application Marker |
| DOT | QUANTIZATION TABLE |
| DHT | HUFFMAN TABLE |
| SOF | Start of frame |
| SOS | Start of scan |
| IMAGE DATA | JPEG IMAGE DATA |
| EOI | End of Image |

FIG.7

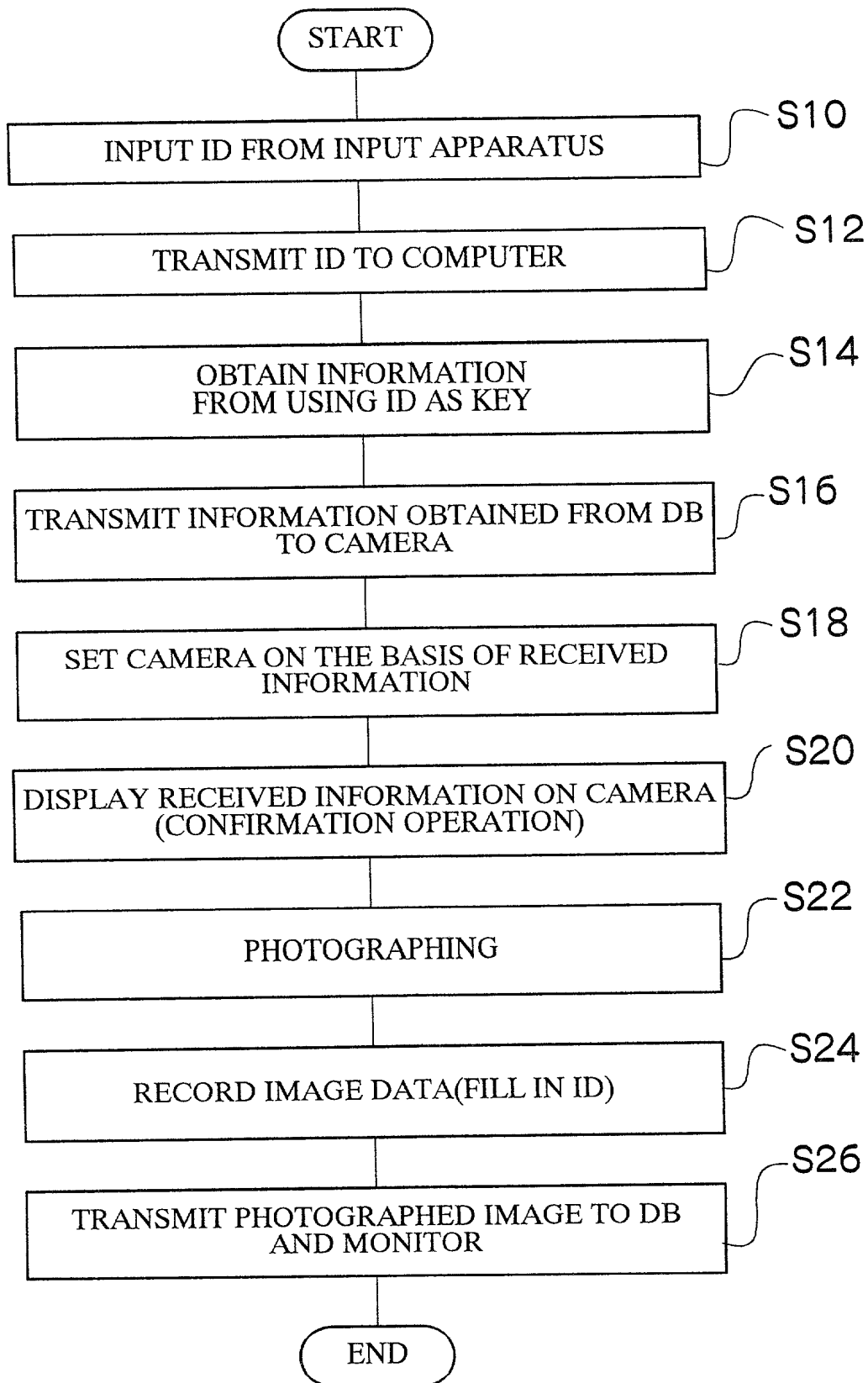

FIG.8

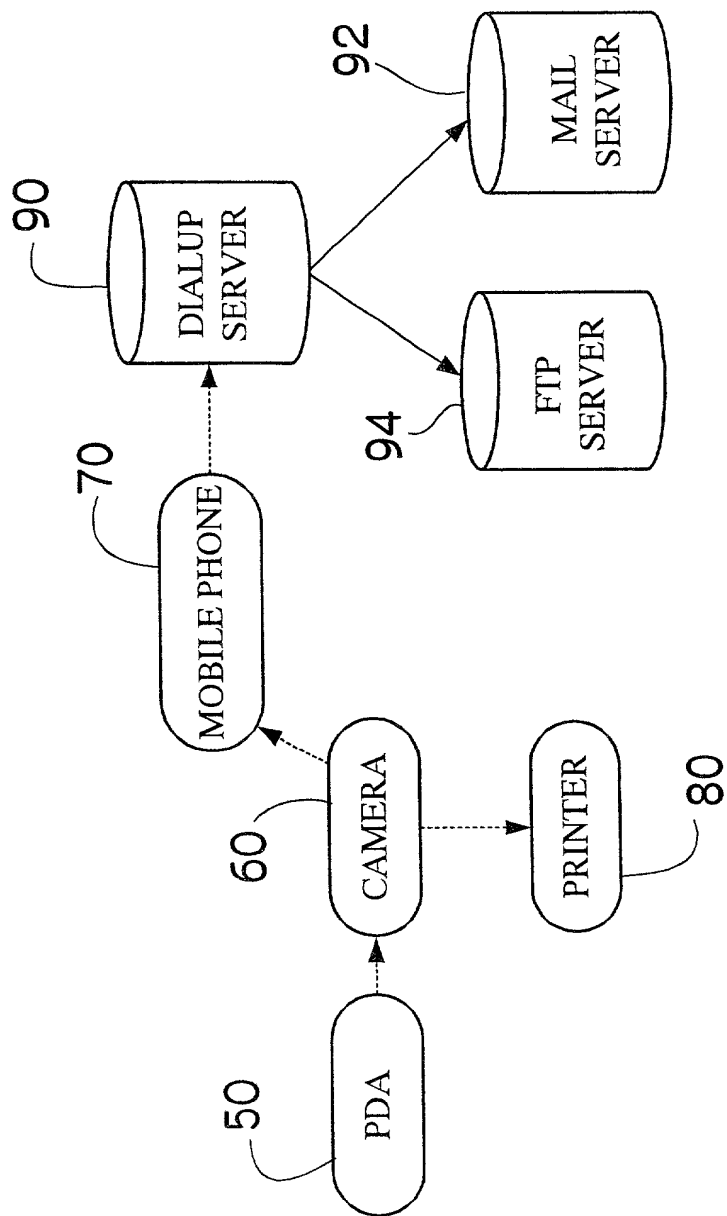

FIG.9

| RECORDED HEADER NAME | RECORDED VALUE |
|-------------------------|---------------------------------------|
| Name | FUJI TARO |
| Mobile-Phone | 090-1111-2222 |
| PPP-TEL | 03-1111-2222 |
| PPP-Account | FUJI |
| PPP-Password | abcdefg |
| e-mail | <u>abcd@fujifilm.co.jp</u> |
| Mail-Server | <u>server.fujifilm.co.jp</u> |
| Mail-Account | <u>FUJI</u> |
| Mail-Password | <u>hijklm</u> |
| FTP-Server | <u>ftp://ftp.fujifilm.co.jp/fuji/</u> |
| FTP-Account | FUJI |
| FTP-Password | <u>opqrstu</u> |
| Printer | ColorPrinter-1 |

FIG.10

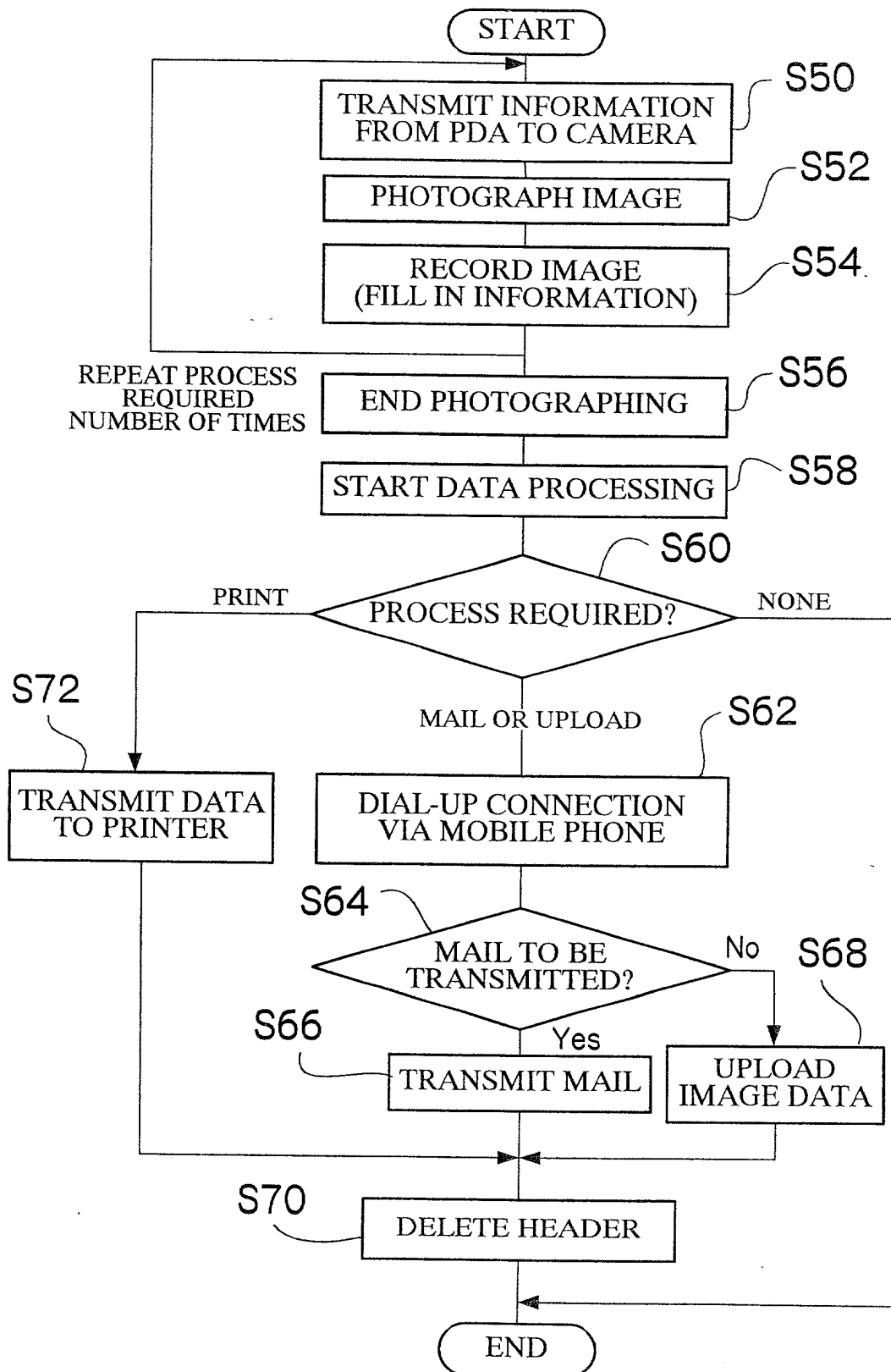

FIG.11

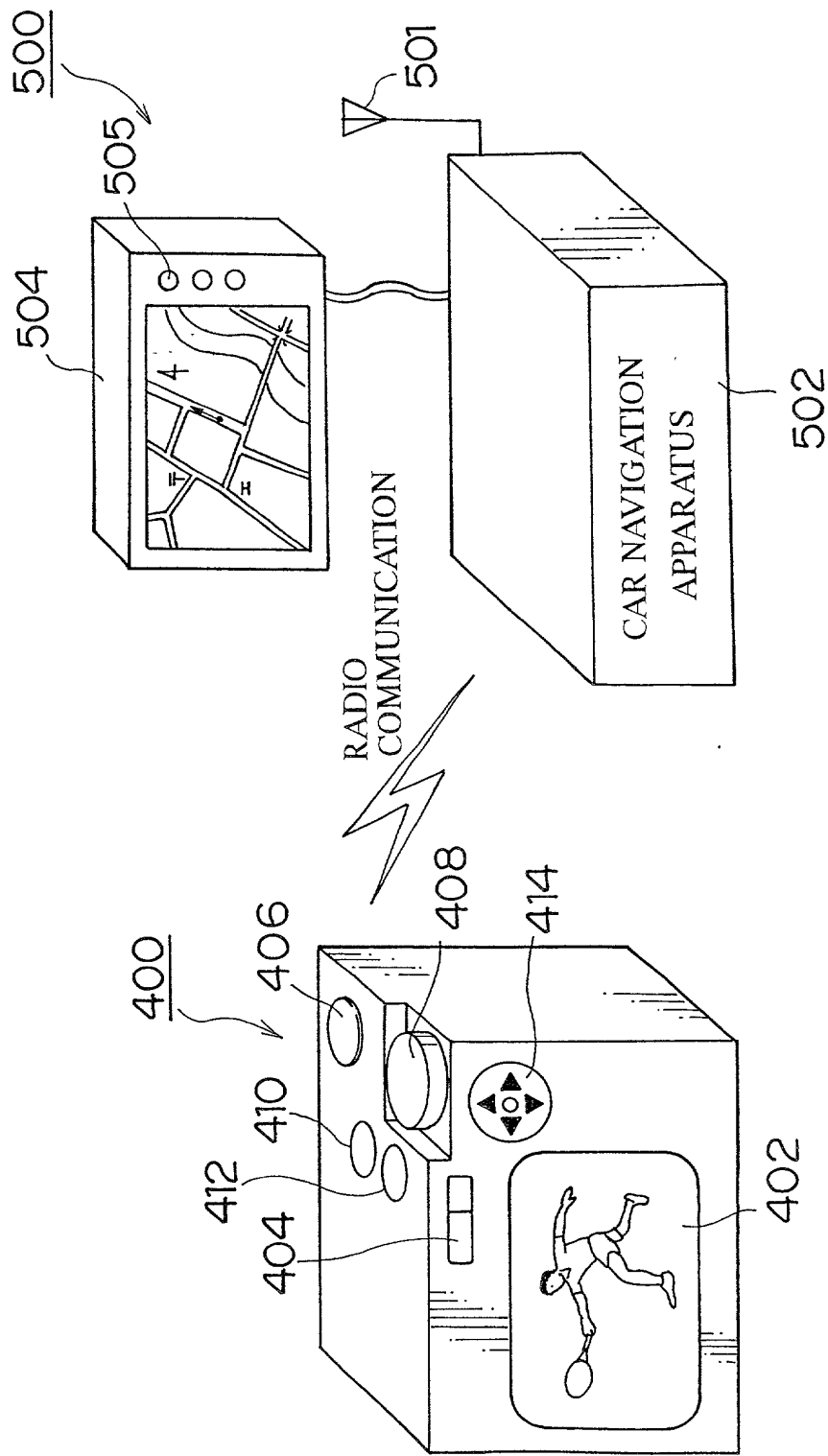

FIG.12

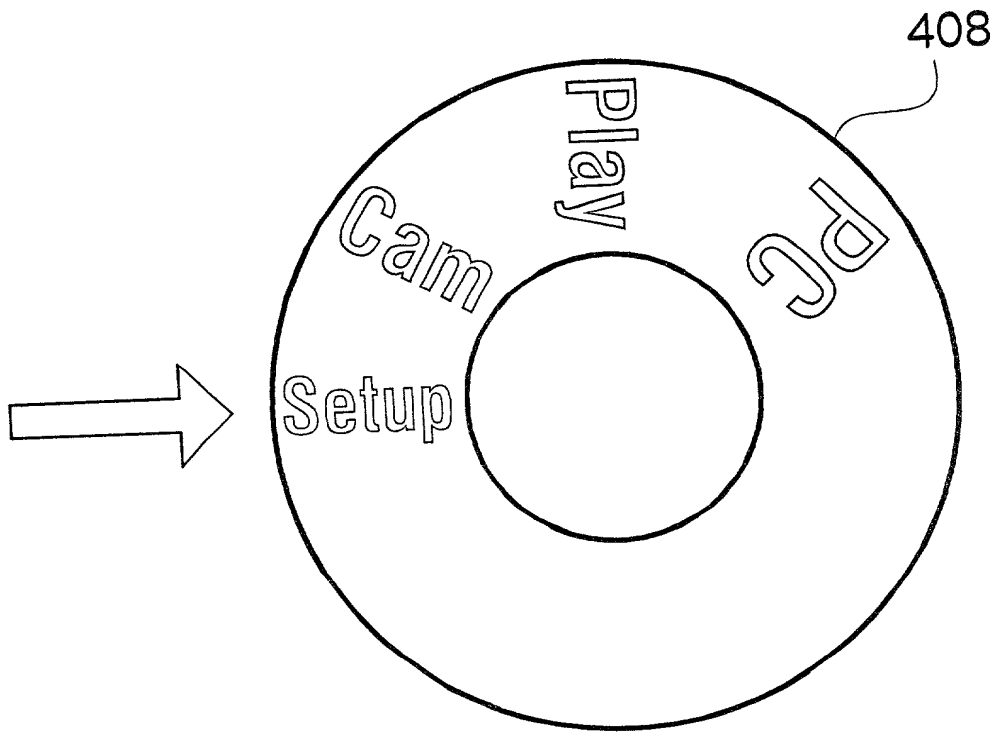

FIG.13

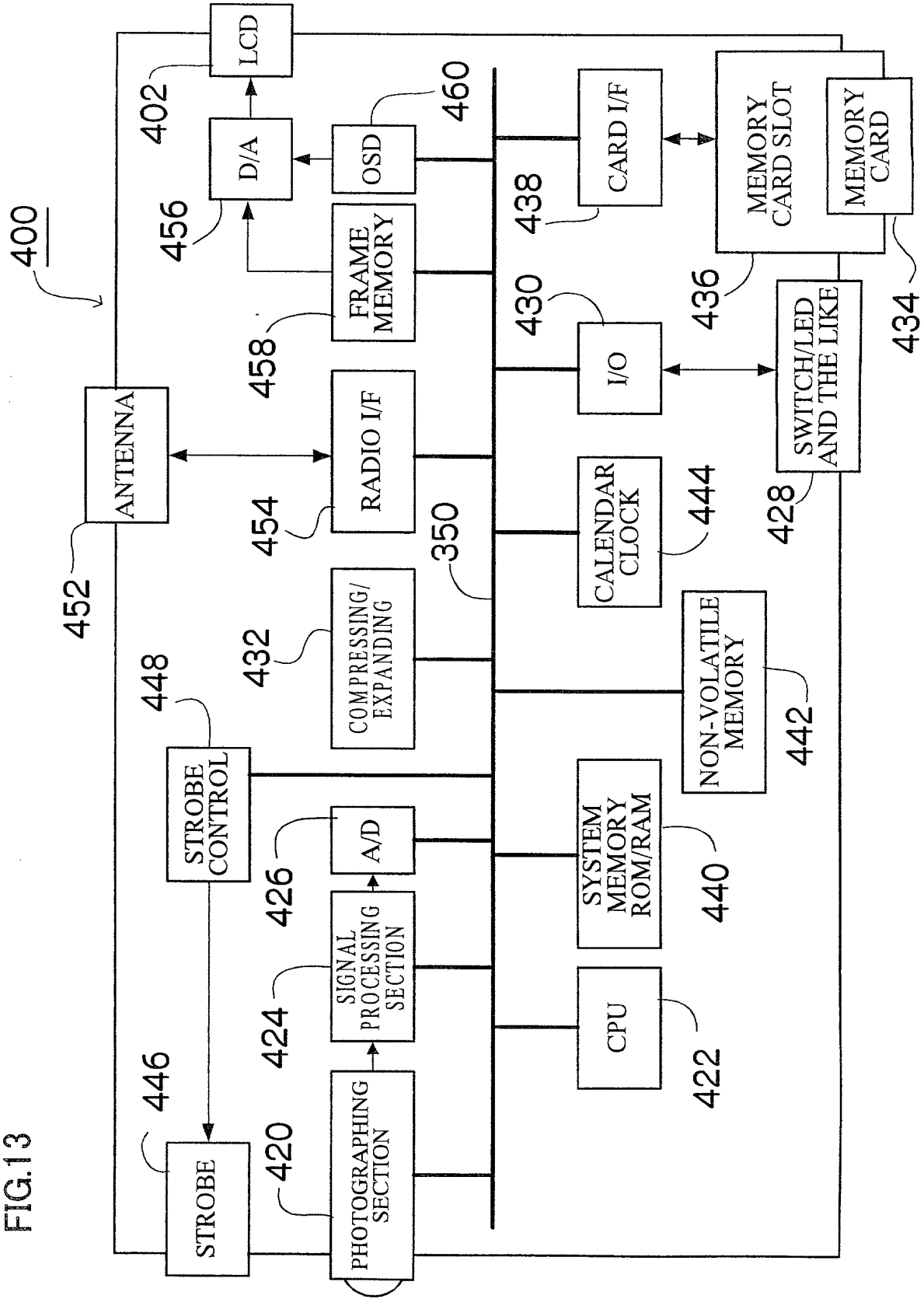

FIG.14

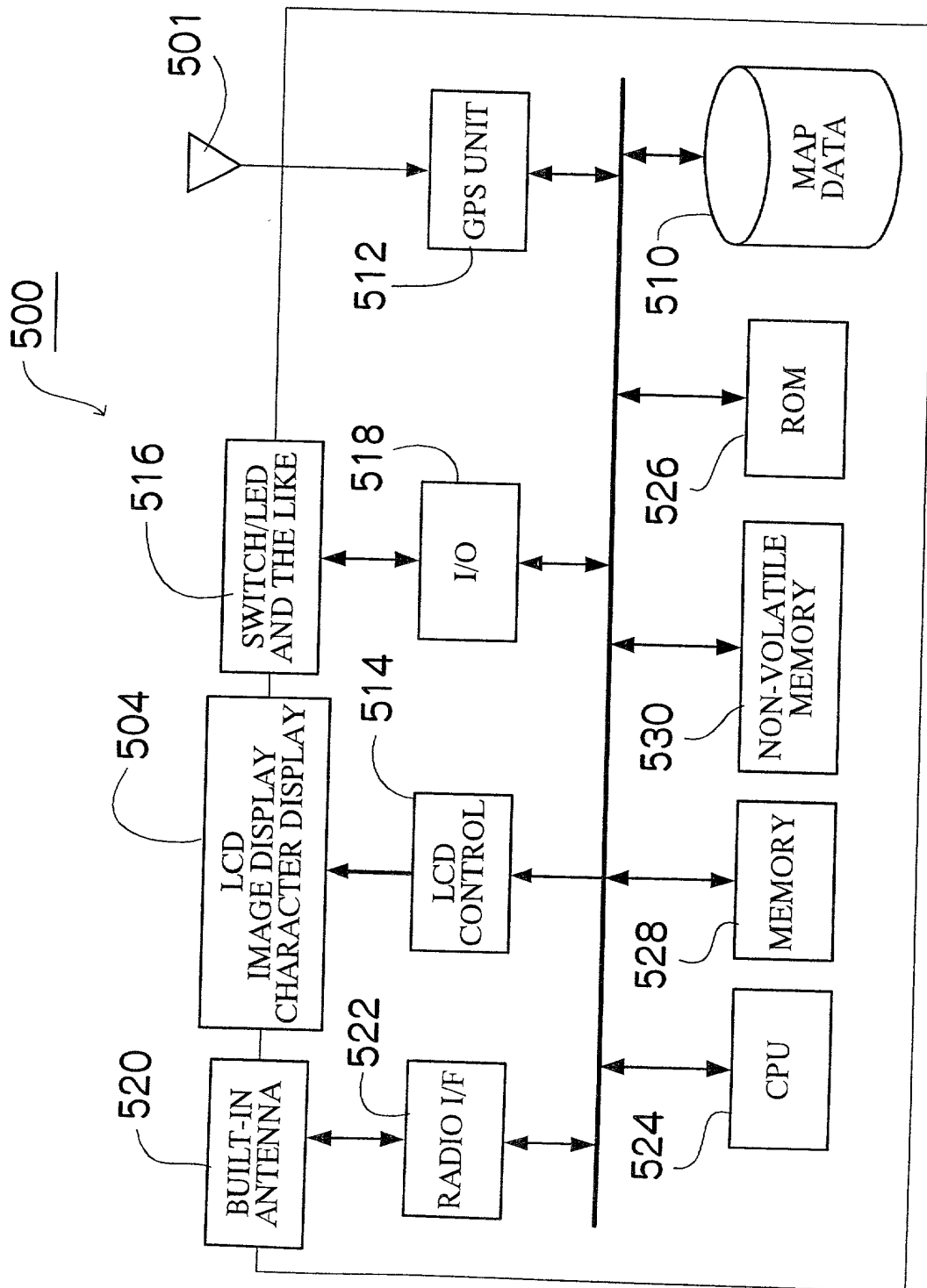

FIG.15

| | |
|--------------------------|-------------------------------|
| "ODAIBA" | DISPLAY INFORMATION(Text) |
| LATITUDE(DEGREE) : N35 | |
| LATITUDE(MINUTE) : 41 | ADDED-TO-IMAGE INFORMATION |
| LATITUDE(SECOND) : 26.7 | |
| LONGITUDE(DEGREE) : E139 | |
| LONGITUDE(MINUTE) : 45 | |
| LONGITUDE(SECOND) : 18.6 | |
| ALTITUDE : 15 | |

FIG.16

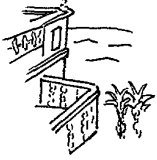
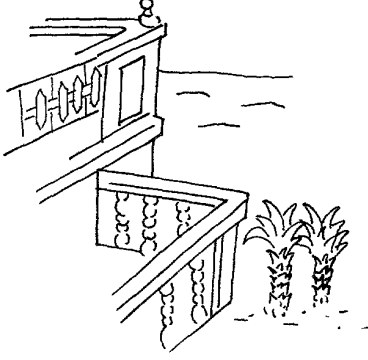
| ADDED-TO-IMAGE INFORMATION (Tag INFORMATION) | |
|--|--|
| PHOTOGRAPHED DATE : | 2000/12/14/10:15:00 |
| LATITUDE(DEGREE) : | N35 |
| LATITUDE(MINUTE) : | 41 |
| LATITUDE(SECOND) : | 26.7 |
| LONGITUDE(DEGREE) : | E139 |
| LONGITUDE(MINUTE) : | 45 |
| LONGITUDE(SECOND) : | 18.6 |
| ALTITUDE : | 15 |
| • • • • | |
| THUMBNAIL |  |
| <p>MAIN IMAGE</p>  | |

FIG.17

SETUP

DATE/TIME : 99/12/14 12:00:00

PHOTOGRAPHING MODE : FINE **NORMAL** ECONOMY

NUMBER OF PIXELS : VGA(640×480) **XGA(1024×768)**

AUTO OFF : 2min

LOCATIONAL INFORMATION : HARUMI

FIG.18

SETUP

DATE/TIME : 99/12/14 12:00:00

PHOTOGRAPHING MODE : FINE **NORMAL** ECONOMY

NUMBER OF PIXELS : VGA(640×480) **XGA(1024×768)**

AUTO OFF : 2min

LOCATIONAL INFORMATION : ODAIBA

FIG.19

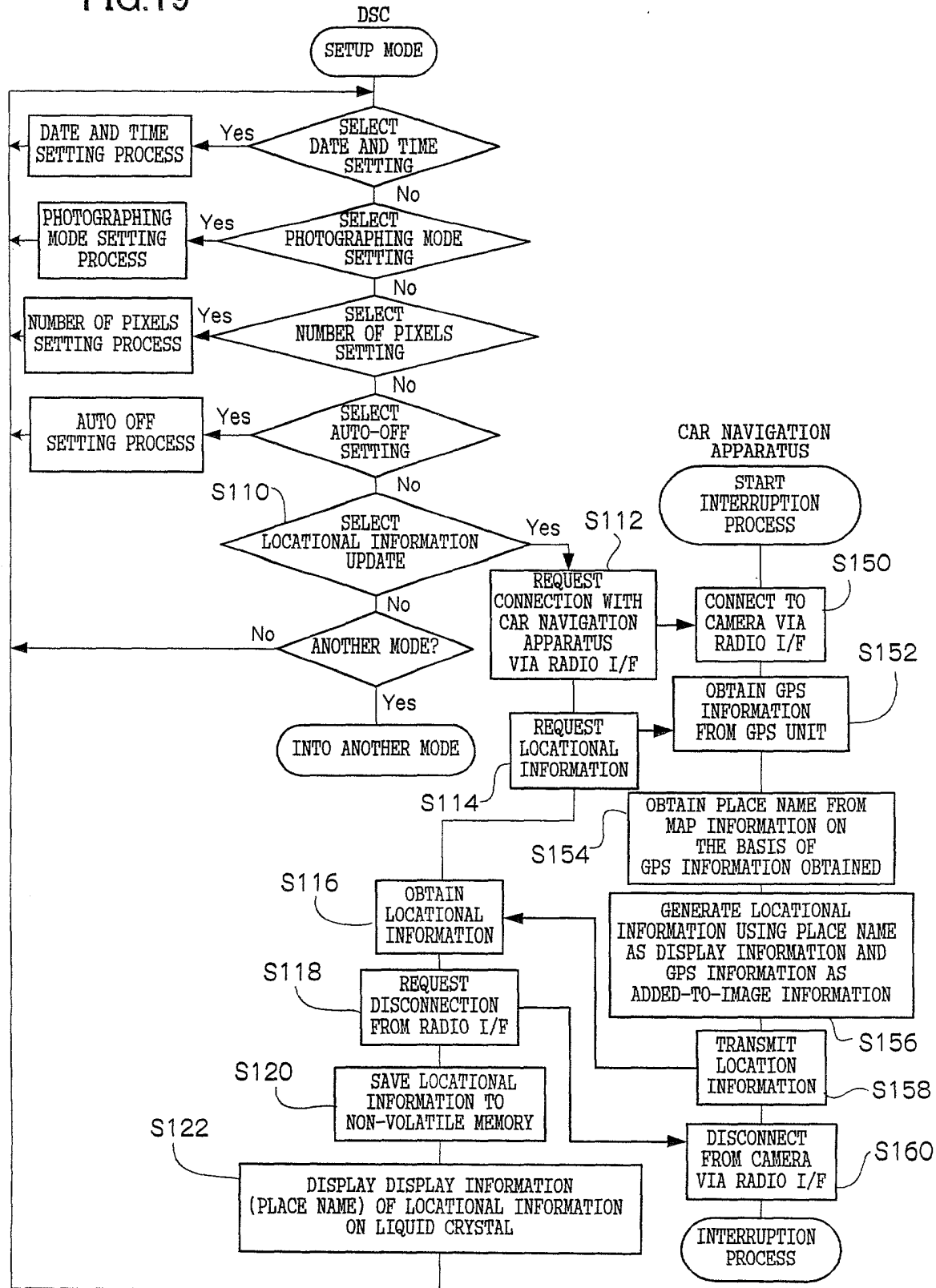

FIG.20

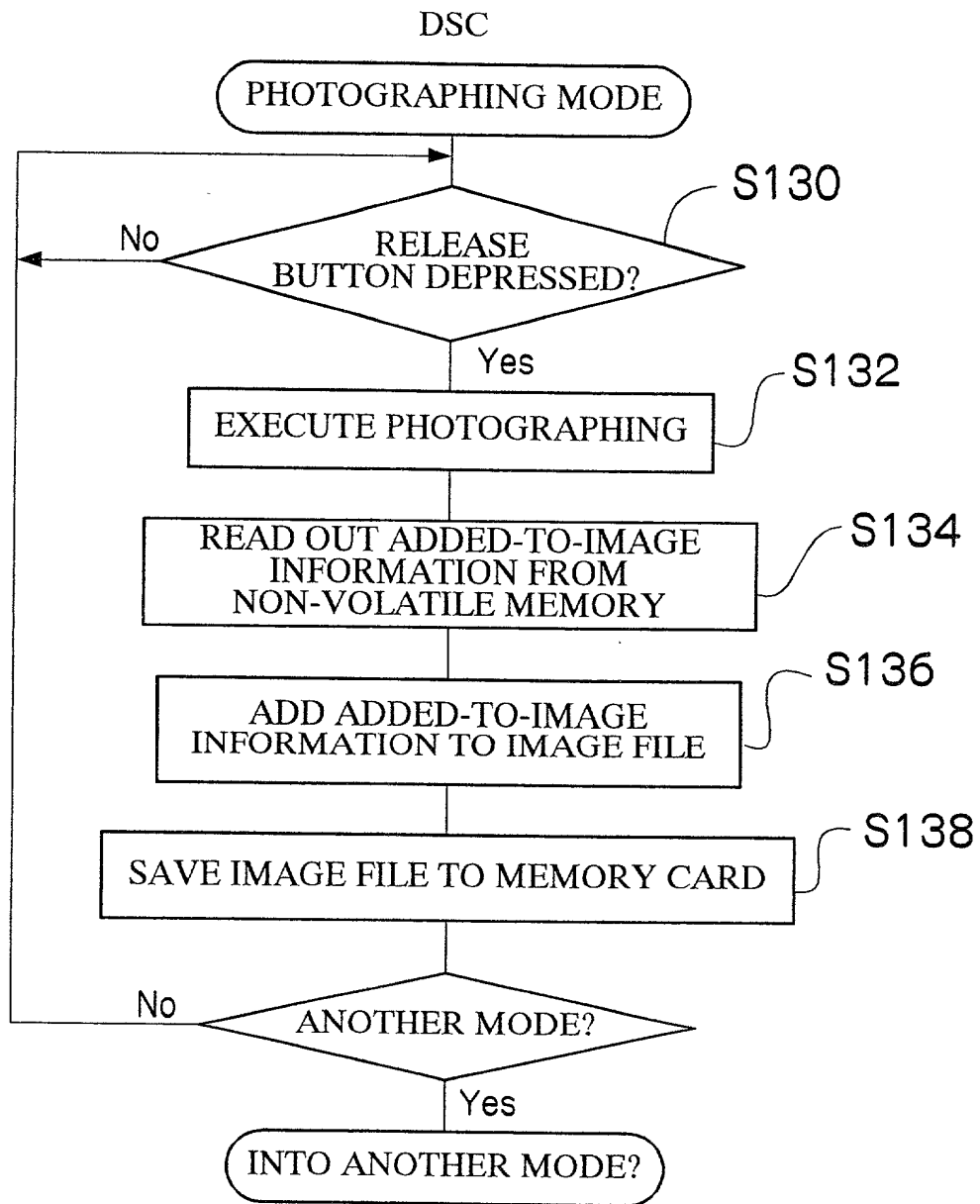

FIG.21


| | |
|---|--|
|  | DISPLAY INFORMATION (THUMBNAIL IMAGE OF PHOTOGRAPH OF PATIENT'S FACE AND PATIENT ID FOR DISPLAY(TEXT) |
| "ID200102081002" | |
| PATIENT ID : 200102081002 ← | PATIENT ID IN ADDED-TO-IMAGE INFORMATION IS BINARY |
| CONSULTING DEPARTMENT ID : 012(INTERNAL MEDICINE) | |
| PHOTOGRAPHED AFFECTED PART : XXXX | ADDED-TO-IMAGE INFORMATION |
| DISEASE NAME : XXXX | |
| | |
| | |
| | |

FIG.22

SETUP

DATE/TIME : 99/12/14 12:00:00

PHOTOGRAPHING MODE : FINE **NORMAL** ECONOMY

NUMBER OF PIXELS : VGA(640×480)

XGA(1024×768)

PATIENT ID : 200102081001

FIG.23

SETUP

DATE/TIME : 99/12/14 12:00:00

PHOTOGRAPHING MODE : FINE **NORMAL** ECONOMY

NUMBER OF PIXELS : VGA(640 X 480) **XGA(1024 X 768)**

PATIENT ID : 200102081002

